

Diagnosis: Oral leishmaniasis

Editor: Husn Frayha

Authors: Taghi Azizi,* Alireza Sadeghipour,† Aliasghar Roohi,* Yalda Nilipour†

The differential diagnosis of gingival hyperplasia with or without hyperplasia of the palate mucosa includes inflammatory gingival hyperplasia, *Dilantin* hyperplasia, inflammatory papillary hyperplasia, and leukemia and lymphoma. Inflammatory hyperplasia of the gingiva usually results from prolonged chronic inflammation of gingival tissue, which could be associated with Vitamin C deficiency, endocrine imbalance, Crohn's disease, or infection, including mucosal leishmaniasis. Gingival hyperplasia usually begins 2 to 3 months after *Dilantin* therapy and is almost entirely confined to the gingival tissue surrounding the teeth. On rare occasions hyperplasia may occur in areas apart from the gingiva, such as the palate, in patients wearing a prosthetic appliance. Papillary

hyperplasia occurs predominately in edentulous patients with dentures. Gingival hyperplasia may be an early finding in patients with leukemia (e.g., AML) or lymphoma, secondary to infiltration of the gingival mucosa.

A biopsy was performed from the oral mucosal lesion. Histological examination revealed pseudoepitheliomatous hyperplasia of the squamous epithelium with dense inflammatory infiltrates in the dermis composed of lymphocytes, plasma cells and histiocytes containing numerous amastigote forms of *Leishmania* (Figure 3). Bone marrow aspiration and trephine examination showed no evidence of dissemination of leishmaniasis. A diagnosis of mucosal leishmaniasis was made and treatment was started with intramuscular meglumine antimoniate (20 mg/kg/day for 20 days). The patient showed a dramatic response and the oral lesions almost completely disappeared.

Discussion

Leishmaniasis is infection by protozoans of the genus *Leishmania*. It is one of the neglected diseases that usually afflict the world's poorest people. Leishmaniasis is transmitted by the bite of sandfly and presents in three forms: cutaneous, mucocutaneous and visceral.¹ Early descriptions of the parasite in cutaneous lesions were done by Cunningham, Borovsky and Wright between 1885 and 1903.² Other forms of leishmaniasis were described later. The clinical manifestation of leishmaniasis depends on the interaction between the characteristic virulence of the species and host immune response.³ Mucosal leishmaniasis is a chronic infection of the mucosal membranes, which in most cases is primary but may develop during or after an attack of visceral leishmaniasis. There are at least 30 species of *Leishmania*, of which 12 named and several un-named species affect man.⁴ *Leishmania* live two quite separate lives—one in the sandfly, the other in mammals. In the sandfly, the organism exists as the promastigote (Leptomonad), and in tissue as the amastigote (leishmanial or aflagellar form).⁵ These parasites are endemic to the tropics of the Americas, parts of Asia, Europe and tropical Africa north of the equator.¹ There are reports of mucosal



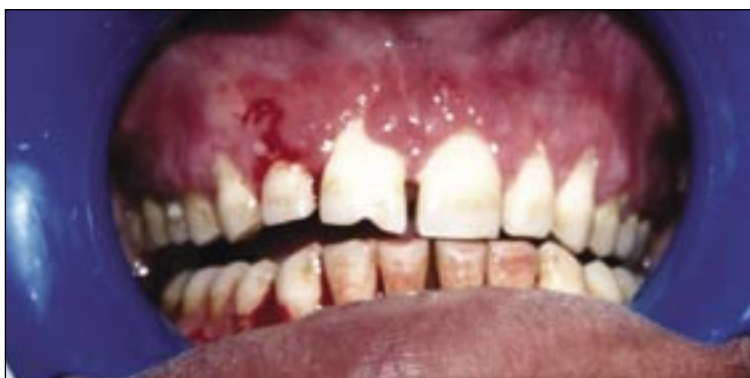

Figure 1. Gingival hypertrophy with bleeding.



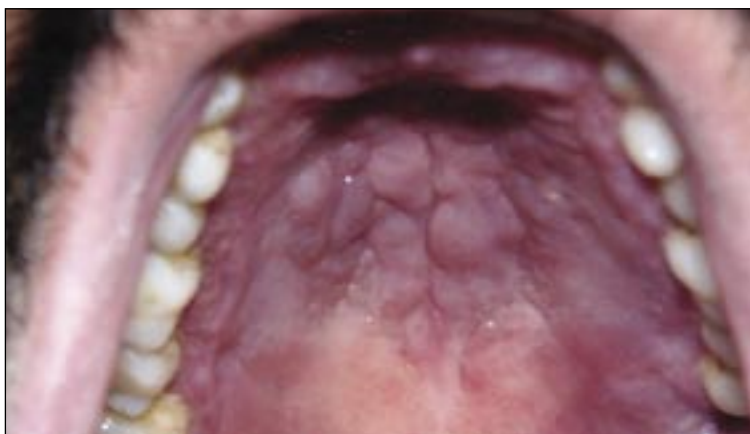

Figure 2. Cobblestone mucosa of the hard palate.

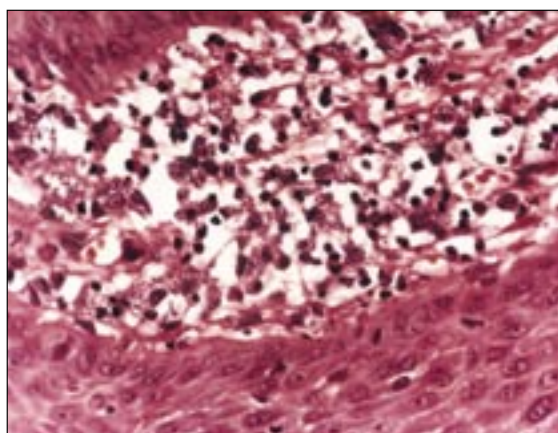

Figure 3. Histology of the oral lesion showing macrophages containing numerous Leishman bodies (H&E stain, X400).

leishmaniasis from different parts of the world, which almost in all cases involve the upper respiratory tract and/or oral mucosa.⁶⁻⁸

In Iran, infection by protozoa usually leads to visceral or cutaneous disease. Primary mucocutaneous or mucosal leishmaniasis is very rare. Our case is among the few reports of this condition from Iran. The clinical picture of this case appears to be more similar to the cases reported from Sudan.⁶ More cases need to be reported from Iran to be able to present the various characteristics, which may be unique to mucosal leishmaniasis in Iran.

References

1. WHO expert committee. *Control of leishmaniasis*. Geneva: World Health Organization, 1990.
2. Ellen C. Denigris, et al. Leishmaniasis. In: *pathology of infections? Diseases*, 1st ed. Stamford: Appleton & Lange, 1997:1191-1204.
3. Pearson RD, Sousa AQ. Clinical Spectrum of leishmaniasis. *Clin Infect Dis*. 1996;22:1-13.
4. Lainson R, Show JJ. Evolution, classification and geographic distribution in: Peters W, Killick-Kendrick R, eds. *The leishmaniasis in biology and medicine*. Vol.1 Orlando: Academic Press, 1987:1-120.
5. Chatterjee KD. Leishmaniasis In: *Parasitology, protozoology and helminthology*. 12th ed. Calcutta: Chatterjee medical publishers. 1980:53-69.
6. el-Hassan AM, Zijlstra EE. Leishmaniasis in sudan. Mucosal leishmaniasis. *Trans R Soc Trop Med Hyg*. 2001 Apr;95 suppl 1:S19-26.
7. Kharfi M, Fazaa B, Chaker E, Kamoun MR. Mucosal localization of Leishmaniasis in Tunisia: 5 cases. *Ann Dermatol Venerol*. 2003 Jan;130:27-30.
8. Milian MA, Bagan JV, Jimenez Y, Perez A, Scully C. Oral leishmaniasis in a HIV- positive patient. Report of a case involving the palate. *Oral Dis*. 2002 Jan;8(1):59-61.