

# Pantothenate kinase-associated neurodegeneration: Clinical aspects, diagnosis and treatments

Saeed Razmeh,<sup>1</sup> Amir Hassan Habibi,<sup>2</sup> Maryam Orooji,<sup>2</sup> Elham Alizadeh,<sup>2</sup> Karim Moradiankookhdan,<sup>3</sup> Behroz Razmeh<sup>3</sup>

<sup>1</sup>Yasuj University of Medical Sciences, Yasuj; <sup>2</sup>Iran University of Medical Sciences, Tehran; <sup>3</sup>Kermanshah University of Medical Sciences, Kermanshah, Iran

## Abstract

Pantothenate Kinase-Associated Neurodegeneration (PKAN) is an autosomal recessive disorder characterized by a mutation in the *PANK2* gene. The clinical presentation may range from only speech disorder to severe generalized dystonia, spasticity, Visual loss, dysphagia and dementia. The hallmark of this disease is eyes of the tiger sign in the medial aspect of bilateral globus pallidus on T2-weighted MRI that is a hyperintense lesion surrounded by hypointensity. Common treatments for PKAN disease include anticholinergics, botulinum toxin, Oral and Intrathecal baclofen, Iron chelation drugs and surgical procedures such as ablative pallidotomy or thalamotomy, Deep brain stimulation. There are many controversies about the pathogenesis and treatment of this disease, and in recent years interesting studies have been done on PKAN disease and other similar diseases. This review summarizes the clinical presentation, etiology, imaging modalities and treatment.

## Introduction

Neurodegeneration with brain iron accumulation (NBIA) is a wide number of neurodegenerative disorders characterized by iron accumulation in the brain, especially basal ganglia, substantia nigra, hippocampus and cerebellar nuclei.<sup>1,2</sup> The typical presentation of NBIA disorder includes dystonia, Parkinsonism, choreoathetosis, mental dysfunction, spasticity, visual disturbance and bulbar dysfunction.<sup>3</sup> The most common form of NBIA is PKAN also known as NBIA-1 that is an autosomal recessive disorder characterized by a mutation in the *PANK2* at locus 20 P12.<sup>3</sup> This disease also has various psychiatry symp-

toms.<sup>4-6</sup> This review aims to describe the clinical manifestation, pathophysiology and the treatment of PKAN disease.

## Materials and Methods

### Etiology

The iron normally accumulated in the basal ganglia, hippocampus, cerebellar nuclei and another subcortical region.<sup>7</sup> The PKAN characterized by a mutation in the *PANK2* that codes the pantothenate kinase 2. Mutations are missense, duplication, deletion, splice site mutation and deletion of exon.<sup>8</sup> This protein kinase is responsible for the phosphorylation of pantothenate and this product combine with cysteine. The cysteine increase in the globus pallidus of patients with PKAN that in association with iron produce free radicals and cell damage.<sup>9,10</sup> The Mutations of *PANK2* also found in patients with HARP (hypoprebetalipoproteinemia, acanthocytosis, retinitis pigmentosa, and pallidal degeneration). The HARP is rare disease and has mental decline, abnormal movement and vision loss.<sup>11</sup>

### Diagnosis

Today, the PKAN disease is diagnosed by magnetic resonance imaging and confirmed with the genetic test.<sup>12</sup> Susceptibility weighted imaging (SWI) and field dependent R2 increase (FDRI) are the choice methods for the diagnosis of this disease and FDRI is more sensitive than SWI for detection of brain iron.<sup>13</sup> We can also use the cranial sonography that detects the over load of iron in midbrain.<sup>14</sup> The hallmark of this disease in the BRAIN MRI is eye of the tiger sign. The eye of the tiger is a hyperintense lesion surrounded by hypointensity in the medial aspect of bilateral globus pallidus on T2-weighted MRI. Central hyperintensity shows gliosis in globus pallidus and the surrounding hypointensity showing iron deposition (Figures 1 and 2).<sup>15</sup> All of the patients with eye-of-the-tiger sign don't have *PANK2* mutation, Streckera *et al.* report a patient with multiple system atrophy (MSA) and systemic lupus erythematoses that has typical Eye of the Tiger sign in T2-weighted MRI.<sup>16</sup> Chaw-Liang Chang also reported a patient with cervical dystonia that has Eye of the Tiger without evidence of *PANK2* gene mutation.<sup>17</sup> This sign also reported in a patient with mitochondrial membrane protein associated neurodegeneration (MPAN).<sup>18</sup> The brain MRI may be normal in the Early Stages of Classic Pantothenate Kinase Associated Neurodegeneration and after the progression of disease, the Eye of the Tiger sign appear.<sup>19</sup>

Correspondence: Saeed Razmeh, Yasuj University of Medical Sciences, Kohgiluyeh and Boyer-Ahmad Province, Yasuj, Shahid Motahari Blvd, Iran.  
E-mail: srazmeh@yahoo.com

Key words: Pantothenate Kinase-Associated Neurodegeneration, Neurodegeneration with brain iron accumulation.

Contributions: the authors contributed equally.

Conflict of interest: the authors declare no potential conflict of interest.

Funding: none.

Received for publication: 30 November 2017.  
Revision received: 29 December 2017.  
Accepted for publication: 4 February 2018.

This work is licensed under a Creative Commons Attribution NonCommercial 4.0 License (CC BY-NC 4.0).

©Copyright S. Razmeh *et al.*, 2018  
Licensee PAGEPress, Italy  
Neurology International 2018; 10:7516  
doi:10.4081/ni.2018.7516

## Classification and presentations

It separated into classic and atypical form. The classic form starts in early childhood with rapid progression of symptoms including Parkinsonism, dystonia, cognitive decline and dementia, dysarthria, spasticity, seizure, optic atrophy, pigmentary retinopathy that disable the patient very severe. Atypical form of disease has later onset and less common than classic form and it may not be recognized by aging and has milder symptoms with slow progression in compared to classic type.<sup>20,21</sup> The neuropsychiatric disorder includes Obsessive-Compulsive Disorder (OCD), depression and schizophrenia-like psychosis.<sup>22</sup> In study that assessed the Intellectual and adaptive behavior functioning 16 children and adults with PKAN, there is varied cognitive expression, also there was an inverse correlation between the onset of the disease and the cognitive impairment.<sup>23</sup> The ophthalmologic manifestation is variable and includes saccadic pursuits, convergence impairment, vertical hypermetric saccades, square wave jerks and pigmentary retinopathy.<sup>24</sup>

## Treatment

### Medications

There is currently no suitable therapy



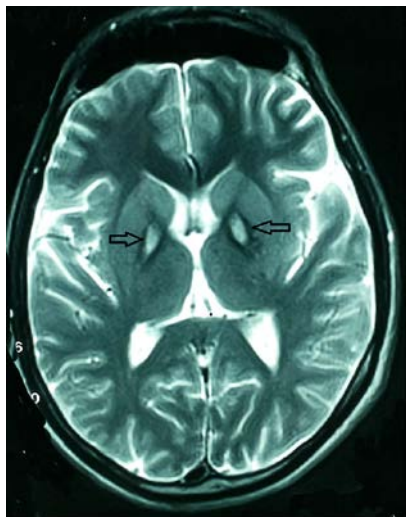

**Figure 1.** T2 weighted Brain magnetic resonance imaging of the patient that shows hyperintense lesion surrounded by hypointensity in the medial aspect of bilateral globus pallidus (eye-of-the-tiger).



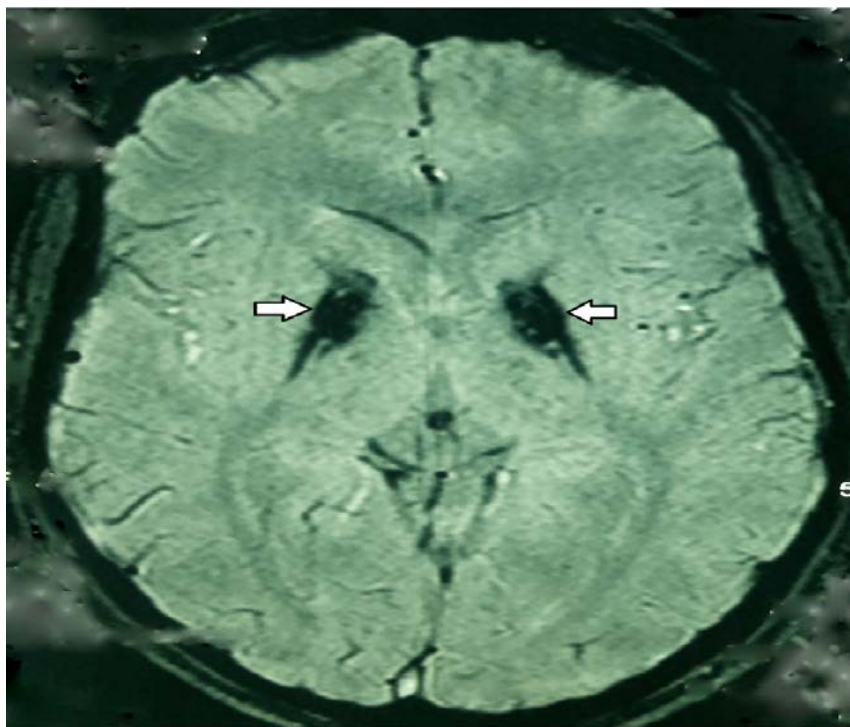

**Figure 2.** Susceptibility weighted imaging (SWI) of the PKAN patient that shows hypointense lesion in the medial aspect of bilateral globus pallidus.

for PKAN patients and different available drugs don't effect on disease progression.<sup>25</sup> Dystonia can be profoundly disabling in the affected patients and progresses over time and involves many parts of the body. It usually treated with anticholinergics, botulinum toxin, Oral and Intrathecal baclofen, benzodiazepines, Clonidine, gabapentin, pregabalin, tetrabenazine and other antispasticity drugs, alone or in combination.<sup>26,27</sup> Vitamin B5 (pantothenate) may be able to improve PKAN patients by increasing levels of CoA and recovery of mitochondrial dysfunction. In mouse models of PKAN with a high-fat ketogenic diet, this drug was able to prevent some neurological symptoms, But to investigate its effects, clinical trial studies should be conducted in the future.<sup>28-30</sup>

### Surgery

Surgical procedures such as Deep brain stimulation are now used for PKAN disease. The benefit effect of Deep brain stimulation, can occur quickly after surgery, But due to the progressive nature of the disease, symptoms may reappear after a while and the disease progresses again.<sup>31,32</sup> In addition to Deep brain stimulation, other surgical procedures including Ablative pallidotomy or thalotomy can also be used, although these surgical procedures are currently less commonly used and replaced by Deep brain

stimulation.<sup>33</sup> In PKAN patients that have severe dystonia, spasticity and pain, intrathecal baclofen (ITB) pump can alleviate the symptoms.<sup>34</sup> Blair Ford *et al.* shows intrathecal baclofen is more effective if the dystonia is associated with spasticity and pain<sup>35</sup> it can also use intraventricular. In a study of Albright *et al* on ten patients with severe generalized secondary and hereditary dystonia, Intraventricular baclofen was effective on dystonia.<sup>36</sup>

### Iron chelation

The drugs currently used include deferiprone, deferoxamine and deferasirox.<sup>37</sup> Nowadays, Deferiprone have attracted the attention of many researchers. It can cross the blood-brain barrier to remove iron and prevent its accumulation.<sup>38,39</sup> In studies that investigated the effect of deferiprone on the NBIA patients, the use of this drug was safe and without adverse effects. In these studies, deferiprone reduced iron load in brain imaging and in clinical evaluations, variable results were obtained which requires further investigation in the future.<sup>40,41</sup>

### References

1. Hayflick SJ. Neurodegeneration with

brain iron accumulation: from genes to pathogenesis. *Semin Pediatr Neurol* 2006;13:182-5.

2. Thomas M, Hayflick SJ, Jankovic J. Clinical heterogeneity of neurodegeneration with brain iron accumulation and pantothenatekinase-associated neurodegeneration. *Movement Disord* 2004; 19:36-42.
3. Hogarth P. Neurodegeneration with brain iron accumulation: diagnosis and management. *J Mov Disord* 2015;8:1-13.
4. Hayflick SJ, Westaway SK, Levinson B, et al. Genetic, clinical, and radiographic delineation of PKAN disease. *N Engl J Med* 2003;348:33-40.
5. Gregory A, Polster BJ, Hayflick SJ. Clinical and genetic delineation of neurodegeneration with brain iron accumulation. *J Med Genet* 2009;46:73-80.
6. Pawar Y, Kalra G. A case of PKAN disease presenting as catatonic schizophrenia. *Indian J Psychiatry* 2013;55:386-9.
7. Hayflick SJ, Westaway SK, Levinson B. Genetic clinical, and radiographic delineation of PKAN disease. *New Engl J Med* 2003;348:33-40.
8. Levi S, Finazzi D. Neurodegeneration with brain iron accumulation: update on pathogenic mechanisms. *Front Pharmacol* 2014;5:99.
9. Hayflick SJ, Westaway SK, Levinson B,

- et al. Genetic, clinical, and radiographic delineation of PKAN disease. *N Engl J Med* 2003;348:33-40.
10. Gregory A, Westaway SK, Holm IE, et al. Neurodegeneration associated with genetic defects in phospholipase A(2). *Neurology* 2008;71:1402-9.
11. Ching KH, Westaway SK, Gitschier J, et al. HARP syndrome is allelic with pantothenate kinase-associated neurodegeneration. *Neurology* 2002;58:1673-4.
12. Kruer MC, Boddaert N, Schneider SA, et al. Neuroimaging features of neurodegeneration with brain iron accumulation. *Am J Neuroradiol* 2012;33:407-14.
13. Schipper HM. Neurodegeneration with brain iron accumulation — Clinical syndromes and neuroimaging. *Biochim Biophys Acta* 2012;1822:350-60.
14. Liman J, Wellmer A, Rostasy K, et al. Transcranial ultrasound in neurodegeneration with brain iron accumulation (NBIA). *Eur J Paediatr Neurol* 2012;16:175-8.
15. Savoiardo M, Halliday WC, Nardocci N, et al. Hallervorden-Spatz disease: MR and pathologic findings. *Am J Neuroradiol* 1993;14:155-62.
16. Strecker K, Hesse S, Wegner F, et al. Schneider Eye of the tiger sign in multiple system atrophy. *Eur J Neurol* 2007;14:e1-2.
17. Chang CL, Lin CM. Eye-of-the-Tiger sign is not Pathognomonic of Pantothenate Kinase-Associated Neurodegeneration in Adult Cases. *Brain Behav* 2011;1:55-6.
18. Yoganathan S, Sudhakar SV, T. Maya, et al. Eye of tiger sign mimic in an adolescent boy with mitochondrial membrane protein associated neurodegeneration (MPAN). *Brain Dev* 2016;38:516-9.
19. Chiapparini L, Savoiardo M, D'Arrigo S, et al. The eye-of-the-tiger sign may be absent in the early stages of classic pantothenate kinase associated neurodegeneration. *Neuropediatrics* 2011;42:159-62.
20. Amaral L, Gaddikeri S, Chapman PR, et al. Neurodegeneration with brain iron accumulation: clinicroadiological approach to diagnosis. *J Neuroimaging* 2015;25:539-51.
21. Meyer E, Kurian MA, Hayflick SJ. Neurodegeneration with brain iron accumulation: enetic diversity and pathophysiological mechanisms. *Ann Rev Genomics Hum Genet* 2015;16:257-79.
22. Loring DW, Sethi KD, Lee GP, Meador KJ. Neuropsychological performance in PKAN disease : a report of two cases. *Neuropsychology* 1990;4:191-9.
23. Freeman K, Gregory A, Turner A, et al. Intellectual and adaptive behaviour functioning in pantothenate kinase-associated neurodegeneration. *J Intellect Disabil Res* 2007;51:417-26.
24. Egan RA, Weleber RG, Hogarth P, et al. Neuroophthamologic and electroreino-graphic finding in pantothenate kinase associated neurodegeneration. *Am J Ophthalmol* 2005;140:167-274.
25. Schneider SA, Bhatia KP, Hardy J. Complicated recessive dystonia Parkinsonism syndromes. *Mov Disord* 2009;24:490-9.
26. Zorzi G, Zibordi F, Chiapparini L, Nardocci N. Therapeutic Advances in Neurodegeneration With Brain Iron Accumulation. *Semin Pediatr Neurol* 2012;19:82-6.
27. Cloud LJ, Jinnah H. Treatment strategies for dystonia. *Exp Opin Pharmacother* 2010;11:5-15.
28. Kuo YM, Hayflick SJ, Gitschier J. Deprivation of pantothenic acid elicits a movement disorder and azoospermia in a mouse model of pantothenate kinase-associated neurodegeneration. *J Inherit Metab Dis* 2007;30:310.
29. Brunetti D, Dusi S, Morbin M, et al. Pantothenate kinase-associated neurodegeneration: altered mitochondria membrane potential and defective respiration in Pank2 knock-out mouse model. *Hum Mol Genet* 2012;21:5294-305.
30. Brunetti D, Dusi S, Giordano C, et al. Pantethine treatment is effective in recovering the disease phenotype induced by ketogenic diet in a pantothenate kinase-associated neurodegeneration mouse model. *Brain* 2014;137:57-68.
31. Umemura A, Jaggi JL, Dolinskas CA, et al. Pallidal deep brain stimulation for longstanding severe generalized dystonia in PKAN disease: case report. *J Neurosurg* 2004;100:706-9.
32. Balas I, Kovacs N, Hollody K. Staged bilateral stereotactic pallidotomy for life-threatening dystonia in a child with PKAN disease. *Mov Disord* 2006;21:82-5.
33. Justesen CR, Penn RD, Kroin JS, Egel RT. Stereotactic pallidotomy in a child with PKAN disease. Case report. *J Neurosurg* 1999;90:551-4.
34. Albright AL, Barry M, Fasick P, et al. Continuous intrathecal baclofen infusion for symptomatic generalized dystonia [clinical studies]. *Neurosurgery* 1996;38:934-9.
35. Ford B, Greene P, Louis ED, et al. Use of intrathecal baclofen in the treatment of patients with dystonia. *Arch Neurol* 1996;53:1241-6.
36. Albright AL, Ferson SS. Intraventricular baclofen for dystonia: techniques and outcomes. Clinical article. *J Neurosurg Pediatr* 2009;3:11-4.
37. Gomber S, Saxena R, Madan N. Comparative efficacy of desferrioxamine, deferiprone and in combination on iron chelation in thalassemic children. *Indian Pediatr* 2004;41: 21-7.
38. Boddaert N, Le Quan Sang KH, Rötig A, et al. Selective iron chelation in Friedreich ataxia: biologic and clinical implications. *Blood* 2007;110: 401-8.
39. Olivieri NF, Brittenham GM, McLaren CE, et al. Long-term safety and effectiveness of iron-chelation therapy with deferiprone for thalassemia major. *New Engl J Med* 1998;339:417-23.
40. Zorzi G, Zibordi F, Chiapparini L, et al. Iron-related MRI images in patients with Pantothenate Kinase-Associated Neurodegeneration (PKAN) treated with Deferiprone: results of a phase II pilot trial. *Mov Disord* 2011;26:1756-9.
41. Cossu G, Abruzzese G, Matta G, et al. Efficacy and safety of deferiprone for the treatment of pantothenate kinase-associated neurodegeneration (PKAN) and neurodegeneration with brain iron accumulation (NBIA): results from a four years follow-up. *Parkinsonism Relat Disord* 2014;20:651-4.