

See discussions, stats, and author profiles for this publication at: <https://www.researchgate.net/publication/280445861>

Overview of Hydatid Disease in Iranian Children

Article · June 2015

DOI: 10.5812/pedinfest.30084v2

CITATIONS

5

READS

106

20 authors, including:



Alireza Fahimzad

Shahid Beheshti University of Medical Sciences

70 PUBLICATIONS 297 CITATIONS

[SEE PROFILE](#)



Abdollah Karimi

Shahid Beheshti University of Medical Sciences

163 PUBLICATIONS 915 CITATIONS

[SEE PROFILE](#)



Sedigheh Rafiei Tabatabaei

Pediatric Infections Research Center, Research Institute for Children health, Shahi...

79 PUBLICATIONS 307 CITATIONS

[SEE PROFILE](#)



Shahnaz Armin

Shahid Beheshti University

65 PUBLICATIONS 212 CITATIONS

[SEE PROFILE](#)

Some of the authors of this publication are also working on these related projects:



Genotyping, antimicrobial resistance and virulence factor gene profiles of vancomycin resistance *Enterococcus faecalis* isolated from blood culture [View project](#)



Leishmania hlh [View project](#)

Overview of Hydatid Disease in Iranian Children

Alireza Fahimzad¹; Abdollah Karimi¹; Sedigheh Rafiei Tabatabaei¹; Shahnaz Armin¹; Roxana Mansour Ghanaei¹; Fatemeh Fallah¹; Farideh Shiva¹; Fatholla Roshanzamir²; Nasser Mostafavi³; Shirin Sayyahfar⁴; Iraj Sedighi⁵; Gholamreza Soleimani⁶; Manijeh Kahbazi⁷; Roya Nikfar⁸; Masomeh Abedini⁹; Reza Arjmand¹⁰; Fatemeh Abdollah Gorji¹¹; Nava Safaei¹²; Shokofeh Noroozi¹²; Azadeh Gharooei^{12,*}

¹Pediatric Infections Research Center, Mofid Children's Hospital, Shahid Beheshti University of Medical Sciences, Tehran, IR Iran

²Pediatric Surgery Research Center, Shahid Beheshti University of Medical Sciences, Tehran, IR Iran

³Department of Pediatrics, Infectious Disease and Tropical Medicine Research Center, Isfahan University of Medical Sciences, Isfahan, IR Iran

⁴Department of Pediatrics, Ali Asghar Children Hospital, Iran University of Medical Sciences, Tehran, IR Iran

⁵Department of Pediatrics, Faculty of Medicine, Hamadan University of Medical Sciences, Hamadan, IR Iran

⁶Children and Adolescent Health Research Center, Zahedan University of Medical Sciences, Zahedan, IR Iran

⁷Tuberculosis and Pediatric Infectious Disease Research Center, Arak University of Medical Sciences, Arak, IR Iran

⁸Department of Pediatric Infectious Diseases, Ahvaz Jundishapur University of Medical Sciences, Ahvaz, IR Iran

⁹Department of Pediatrics, Faculty of Medicine, Sanandaj University of Medical Sciences, Sanandaj, IR Iran

¹⁰Department of Pediatrics, Faculty of Medicine, Alborz University of Medical Sciences, Karaj, IR Iran

¹¹Medical Research Development Center, Shahid Beheshti University of Medical Sciences, Tehran, IR Iran

¹²Medical Faculty, Shahid Beheshti University of Medical Sciences, Tehran, IR Iran

*Corresponding author: Azadeh Gharooei, Medical Faculty, Shahid Beheshti University of Medical Sciences, Tehran, IR Iran. Tel/Fax: +98-2122226941, E-mail: azadeh.gh67@gmail.com

Received: May 19, 2015; Revised: May 26, 2015; Accepted: May 30, 2015

Background: Hydatid disease (HD) is still an important health hazard in the world. This disease is a parasitic infestation endemic in many sheep- and cattle-raising areas such as Iran.

Objectives: This study aimed to review the clinical manifestations, laboratory aspects, imaging findings, and management of HD.

Patients and Methods: Data were collected from the medical records of patients diagnosed with HD in eight referral hospitals in different provinces of Iran from 2001 to 2014.

Results: Overall, 161 children at a mean age of 9.25 ± 3.37 years (age range = 1 - 15 years old) hospitalized with a definite diagnosis of the hydatid cyst between 2001 and 2014 were studied. The male-to-female ratio was 1.6:1. The most commonly involved organ was the lung (67.1%), followed by the liver (44.1%) and a combined liver and lung involvement was found in 15.5% of the patients. The cysts were found more frequently in the right lobe of the liver and lung than in the left lobe. The most frequent complaints were fever (35.4%) and abdominal pain (31.7%), and the most frequent sign was an abdominal mass in the liver involvement and cough in the lung involvement. There was a high eosinophil count ($> 500/\text{micL}$) in 41% of our cases. A high erythrocyte sedimentation rate (> 30) or positive C-reactive protein (based on the qualitative method) was found in 18.6% of the patients and leukocytosis $> 15000/\text{micL}$ in 29.2% of the children. Ultrasonography was the main imaging test, with an accuracy rate of 96%, and chest X-ray was helpful in 88.6% of the cases. Surgery was performed in 89% of the patients, and selective patients underwent percutaneous aspiration-injection-reaspiration drainage or medical treatment.

Conclusions: The lung was the most commonly involved organ in the children recruited in the present study. Given the high probability of multiple organ involvement, we recommend that patients with HD be assessed via ultrasonography and chest X-ray. In endemic regions, unexplained eosinophilia should be considered as a parasitic disease like HD and its complications.

Keywords: Echinococcosis; Parasitic Diseases; Children

1. Background

Hydatid disease (HD), also known as hydatidosis, is still a global problem in highly endemic areas such as Iran (1, 2). The hydatid cyst is the larval stage of *Echinococcus granulosus*, which is hosted by dogs and other canines (3, 4). Humans are intermediate hosts by eating the tapeworm eggs (5). According to recent estimations, echinococcosis is responsible for about 1 - 220/10000 infections in the common areas (2, 6, 7).

HD is commonly asymptomatic, and often the cysts are

detected incidentally (8). In other cases, the symptoms vary largely and are non-specific, depending on the location, size, rupture, and infection of the cysts (9). The liver and lung are the most commonly involved organs in humans; and in children, the lung is more frequently infected (10-14). An elevated eosinophil count in a patient from an endemic region accompanied by non-specific symptoms such as abdominal pain, abdominal mass, and cough, is suggestive of HD (15). The diagnosis is usually made via

imaging modalities (i.e. ultrasonography and chest X-ray) and confirmed by pathology (16). Surgery is the chief therapeutic method for the management of HD, although currently percutaneous aspiration-injection-reaspiration drainage is regarded as a first choice in many cases (9, 14).

The present study was performed to evaluate the epidemiological aspects, clinical presentations, paraclinical findings, and management of HD in Iranian children.

2. Objectives

We sought to review the clinical manifestations, laboratory aspects, imaging findings, and management of HD.

3. Patients and Methods

In this retrospective study, we investigated the medical records of 161 patients (1 - 15 years old) with a definite diagnosis of HD admitted to eight major referral hospitals of Iran during a 13-year period (2001 - 2013). Data were collected on sex, age, clinical manifestations, anatomical location of the cysts, size and number of the cysts, laboratory tests, and therapeutic management. Statistical analysis was carried out using statistical package for the social sciences (SPSS) version 18.

4. Results

The study population consisted of 99 (61.5%) boys and 62 (38.5%) girls (range = 1 - 15 years old) from eight teaching referral hospitals around Iran (Table 1).

Echinococcosis was diagnosed in all our patients via pathology. The mean age of the study population was 9.25 ± 3.37 years, and most of the affected patients (49.1%) were in the age range of 6 to 10 years old (Figure 1).

The most frequent anatomical location of the hydatid cysts was the lung (in 108 (67.1%) patients), followed by the liver (in 71 (44.1%) patients). Additionally, the cysts were detected in the kidney (2.5%), spleen (2.5%), brain (1.9%), colon (1.2%), heart (0.6%) and eye (0.6%). Multiple organ involvement was found in 32 (19.8%) patients, with a single-to-multiple ratio of about 4:1. There was no significant statistical difference between age ($P = 0.551$) or gender ($P = 0.243$) and the anatomical location of the cysts.

Our patients had totally 335 cysts: 181 (54%) with right-sided and 138 (41%) with left-sided cysts. Regarding size, 130 (39%) cysts were smaller than 5 cm in diameter, 157 (47%) cysts were between 5 and 10 cm in diameter, and 47 (14%) cysts were more than 10 cm in diameter (Table 2).

Fever was the most common complaint (35.4%). Cough was the most common symptom associated with the lung hydatid cyst (29.8%) and an abdominal mass was more common in the liver hydatidosis (9.3%) (Table 3).

Laboratory data showed eosinophilia ($\geq 500/\text{micL}$) in 66 children, leukocytosis ($\text{WBC} \geq 15000/\text{micL}$) in 47 patients, erythrocyte sedimentation rate ($\text{ESR} \geq 30$) and positive C-reactive protein (CRP) in 30 patients, and anemia ($\text{Hb} \leq 11 \text{ g/dL}$) in 28 patients. We assessed the abdominal sonography reports in 87 patients, which revealed the hydatid liver

cyst in 83 (95.4%) cases. There were 79 chest X-ray reports, 70 (88.6%) of which suggested the lung hydatid cyst. Computed tomography (CT) scan confirmed the diagnosis in all the patients suspected of having the cyst (Table 4).

Table 1. Number of the Patients From the Eight Teaching Referral Hospitals ^a

University-Hospital	Values
Isfahan-Emam Hosein	45 (28)
Shanhid Beheshti-Mofid	32 (19.9)
Zahedan-Ali Ebne Abitaleb	24 (14.9)
Kordestan-Besat	14 (8.7)
Kermanshah-Emam Reza	13 (8.1)
Iran-Ali Asghar	12 (7.5)
Hamedan-Besat	12 (7.5)
Arak-Amir Kabir	9 (5.6)
Total	161 (100)

^a Values are presented as No. (%).

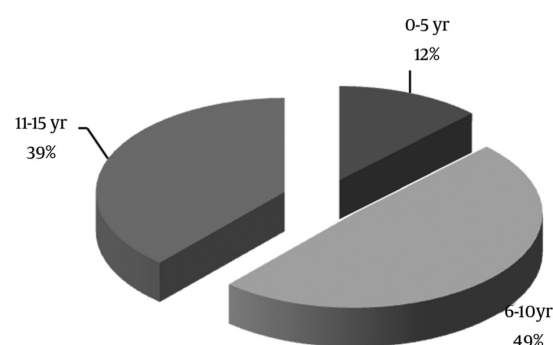

Figure 1. Distribution of the Patients' Age

Table 2. Location of the Hydatid Cysts in the 161 Patients ^a

Location	No. of Patients	No. of Cysts
Liver	71 (44.1)	137 (40.5)
Right lobe	54 (57.4)	78 (56.9)
Left lobe	40 (42.6)	59 (43.1)
Lung	108 (67.1)	182 (54.3)
Right upper lobe	15 (11.1)	21 (11.5)
Right lower lobe	52 (38.2)	66 (36.3)
Right intermediate lobe	11 (8.1)	16 (8.8)
Left upper lobe	19 (13.9)	26 (14.3)
Left lower lobe	39 (28.7)	53 (29.1)
Other sites	15 (9.3)	16 (4.8)
Spleen	4 (2.5)	5 (31.25)
Kidney	4 (2.5)	4 (25)
Brain	3 (1.9)	3 (18.75)
Colon	2 (1.2)	2 (12.5)
Heart	1 (0.6)	1 (6.25)
Eye	1 (0.6)	1 (6.25)
Total	161 (100)	335 (100)

^a The values are presented as No. (%).

Table 3. Chief Complaints of the 161 Patients ^a

Chief Complaint	Values
Fever	57 (35.4)
Abdominal pain	51 (31.7)
Cough	48 (29.8)
Chest pain	34 (21.1)
Dyspnea	34 (21.1)
Nausea/vomiting	21 (13)
Weight loss	20 (12.4)
Anorexia	20 (12.4)
Abdominal mass	15 (9.3)
Pulmonary effusion	14 (8.7)
Hepatomegaly	12 (7.5)
Hemoptysis	11 (6.8)
Lung abscess	11 (6.8)
Respiratory distress	8 (5)
Allergic reaction	6 (3.7)
Cholestasis	3 (1.9)
Urinary tract infection	3 (1.9)
Biliary colic	2 (1.2)
Liver abscess	2 (1.2)
Splenomegaly	2 (1.2)
Seizure	2 (1.2)
Incidental findings	24 (14.9)

^a The values are presented as No. (%).**Table 4.** Radiological Findings of the 161 Patients ^a

Radiologic Findings	Values
Chest X-ray, n = 79	
Normal	9 (11.4)
Abnormal	70 (88.6)
Pure cyst	35 (44.3)
Ruptured	21 (26.6)
Mass	7 (8.9)
Abscess formation	5 (6.3)
Calcification	2 (2.5)
Sonography, n = 87	
Normal	4 (4)
Abnormal	83 (96)
Pure cyst	55 (52.4)
Daughter cyst	14 (13.3)
Ruptured	7 (6.7)
Calcification	3 (2.9)
Coarse echo	2 (1.9)
Mass	1 (1)
Abscess formation	1 (1)
Computed tomography scan, n = 87	
Normal	0 (0)
Abnormal	87 (100)
Pure cyst	45 (51.7)
Ruptured	18 (20.7)
Abscess formation	9 (10.3)
Daughter cyst	7 (8)
Mass	5 (5.7)
Calcification	3 (3.4)

^a The values are presented as No. (%).

Overall, 143 (89%) patients underwent surgery, 12 (7%) patients were treated with percutaneous aspiration-injection-reaspiration drainage, and 6 (4%) patients were prescribed medication. Four out of these 6 patients were transferred to other hospitals for surgery.

5. Discussion

HD is still a health hazard in endemic countries (14). In the present study on 161 children in an age range of 1 - 15 years old, the demographical characteristics and infected sites, clinical presentations, paraclinical data, and treatment strategy were assessed. The majority of the study population were male (61.5% vs. 49.1%), and the mean age was 9.25 ± 3.37 years. Based on our findings, the lung was the most commonly involved organ (67%), followed by the liver (44%), and the combined organ involvement was seen in 19.8% of the cases. Generally, the right side was the dominant site of infection (54%). Laboratory data showed elevated eosinophil counts in 41% and ESR/CRP in 18.6% of the patients. Chest X-ray and abdominal sonography constituted the principal imaging modalities with respective accuracy rates of 88% and 96%.

The mean age of our patients was 9.25 ± 3.37 years, and 49.1% of them were in the age range between 6 and 10 years old. Males and females comprised 61.5% and 38.5% of the study population, correspondingly (male-to-female ratio = 1.6:1). Vlad et al. (8) studied 82 cases at a mean age of 10.8 years, the majority of them being between 10 and 14 years old. The female-to-male ratio was 1.6:1 (8). Djuricic et al. (18) reported the mean age of 10.1 ± 3.8 years in their study, which included 149 patients under 18 years of age. The authors found no significant difference in terms of the gender of their patients. In a large Iranian study, Mirshemirani et al. (1) reported the mean age of 11.8 ± 4.6 years in 100 patients. In our study, chiming in with the other studies, pre-adolescent years (between 8 and 12 years old) accounted for the most frequent age at clinical presentation. In Iran, various studies have demonstrated that boys are more likely to be infected by Eosinophilic gastroenteritis than girls. It should also be borne in mind that in Iran, boys tend to spend more time outdoors than girls, which can explain the higher incidence of HD in the male cases in our study.

Chaouachi et al. (17) studied 1195 cases of the hydatid cyst in children aged between 2 and 15 years at the Children's Hospital in Tunis and reported that the most commonly involved organ was the lung (in 643 cases), followed by the liver (in 486 cases). Their result is similar to that in our study insofar as the lung was the most commonly involved organ (49.7%) in our patients, which is concordant with the results of some other similar studies on children (3, 4, 11). Nevertheless, there are some other studies that show a larger number of hydatid cysts in the liver than in the lung among children (8, 18, 19). Various genotypes of *Echinococcus granulosus* isolated from different animal sources can be responsible for the heterogeneity of the results and may contribute to a clinically or histologi-

cally heterogeneous disease (20, 21). Combined liver and lung involvement was detected in 15.5% of our cases, with the percentage of other combinations of the infected sites being 4.7%, which is in line with some other surveys performed in children (6% - 16%) (18, 22, 23). It is vitally important that the combined organ involvement not be missed because the maltreatment of the hydatid cyst can result in recurrence in patients.

The frequency of the uncommon anatomical locations of the hydatid cysts in the present study was 9.3%; the spleen and kidney comprised the majority of such locations. These results are slightly higher than those in the literature on the prevalence of hydatid cysts in the spleen (0.9% - 8%) and kidney (18, 23-33).

Single organ involvement was 80.2% in our study, and the single-to-multiple-organ ratio was 4:1, which is similar to those reported by Oudni-M'Rad et al. (4.3:1 in children) (23) and Talaiezhadeh and Maraghi (5.7:1 in children) (34). The highest ratio was reported by Al-Shibani et al. (38:1) in cases under 20 years old (35).

Only a few studies have reported such laboratory data as eosinophil or WBC counts and ESR values (36-38). In a review article by Moro and Schantz (39), eosinophilia was found in fewer than 25% of the cases with HD. Our results showed eosinophilia ($\geq 500/\mu\text{L}$) in 41% and ESR ≥ 30 or positive CRP in 18.6% of the study population. We used a value range that was different from the one employed by Vlad et al. (8) as they found higher figures in their survey (eosinophilia $\geq 5\%$ in 59% and ESR ≥ 10 in 68.7% of the pediatric patients). We think that the higher rate of this laboratory marker can be related to the higher risk of complications such as rupture and, accordingly, recommend that sufficient attention be paid to these results in hydatidosis patients.

Among our pediatric patients, the lung was the most commonly involved organ. We would, therefore, urge that physicians be aware of different radiological forms of echinococcosis on chest X-ray in endemic areas and consider the probability of multiple cysts or multiple organ involvement.

Funding/Support

This study was supported by Pediatrics Infections Research Center (PIRC) of Shahid Beheshti University of Medical Sciences.

References

- Mirshemirani A, Khaleghnejad A, Kouranloo J, Sadeghian N, Rouzrokh M, Hasas-Yeganeh S. Liver Hydatid Cyst in Children (A 14-year Review). *Iran J Pediatr*. 2011;**21**(3):385-9.
- Harandi MF, Hobbs RP, Adams PJ, Mobedi I, Morgan-Ryan UM, Thompson RC. Molecular and morphological characterization of *Echinococcus granulosus* of human and animal origin in Iran. *Parasitology*. 2002;**125**(Pt 4):367-73.
- Tensaw IM. Hydatid cyst in children. *Ann Ped Surg*. 2010;**6**(2):98-104.
- Cherry J, Demmler-Harrison GJ, Kaplan SL, Steinbach WJ, Hotez PJ. *Feigin and Cherry's Textbook of Pediatric Infectious Diseases*. Elsevier - Health Sciences Division; 2013.
- Mandell GL, Bennett JE, Dolin R. *Principles and Practice of Infectious Diseases*. Elsevier Books, Oxford; 2004.
- Sadjjadi SM. Present situation of echinococcosis in the Middle East and Arabic North Africa. *Parasitol Int*. 2006;**55** Suppl:S197-202.
- Rokni MB. The present status of human helminthic diseases in Iran. *Ann Trop Med Parasitol*. 2008;**102**(4):283-95.
- Vlad DC, Neghina AM, Dumitrascu V, Marincu I, Neghina R, Calma CL. Cystic echinococcosis in children and adults: a seven-year comparative study in western Romania. *Foodborne Pathog Dis*. 2013;**10**(2):189-95.
- Schantz PM, Kern P, Brunetti E. Echinococcosis. *Tropical Infectious Diseases: Principles, Pathogens & Practice*. 2011. pp. 824-38.
- Celik M, Senol C, Keles M, Halezeroglu S, Urek S, Haciibrahimoglu G, et al. Surgical treatment of pulmonary hydatid disease in children: report of 122 cases. *J Pediatr Surg*. 2000;**35**(12):1710-3.
- Beggis I. The radiology of hydatid disease. *AJR Am J Roentgenol*. 1985;**145**(3):639-48.
- Karaoglanoglu N. Giant hydatid lung cysts. *European Journal of Cardio-Thoracic Surgery*. 2001;**19**(6):914-7.
- Khan RA, Wahab S, Chana RS, Fareed R. Isolated retroperitoneal hydatid cyst in a child: a rare cause of acute scrotal swelling? *J Pediatr Surg*. 2010;**45**(8):1717-9.
- Mirshemirani A, Razavi S, Sadeghian N. Surgical treatment of pulmonary hydatid cyst in 72 children. *Tanaffos*. 2009;**8**(1):56-61.
- Muller R, Wakelin D. Worms and Human Disease. 2002.
- Brunetti E, White ACJ. Cestode infestations: hydatid disease and cysticercosis. *Infect Dis Clin North Am*. 2012;**26**(2):421-35.
- Chaouachi B, Ben Salah S, Lakhoua R, Hammou A, Gharbi HA, Saied H. [Hydatid cysts in children. Diagnostic and therapeutic aspects. Apropos of 1195 cases]. *Ann Pediatr (Paris)*. 1989;**36**(7):441-4.
- Djuricic SM, Grebeldinger S, Kafka DI, Djan I, Vukadin M, Vasiljevic ZV. Cystic echinococcosis in children - the seventeen-year experience of two large medical centers in Serbia. *Parasitol Int*. 2010;**59**(2):257-61.
- Şehitoğlu A. Our results in surgical treatment of hydatid cyst of the lungs. *Eur J General Med*. 2007;**4**(1):5-8.
- Vahedi MA, Vahedi ML. Demographics of patients with surgical and nonsurgical cystic echinococcosis in East Azerbaijan from 2001 to 2012. *Pak J Biol Sci*. 2012;**15**(4):186-91.
- Ahmadi N, Dalimi A. Characterization of *Echinococcus granulosus* isolates from human, sheep and camel in Iran. *Infect Genet Evol*. 2006;**6**(2):85-90.
- Talaiezhadeh A, Paziari F. The factors of arteriovenous fistula failure in hemodialysis patient. *Saudi Med J*. 2006;**27**(1):114-6.
- Oudni-M'Rad M, M'Rad S, Gorcii M, Mekki M, Belguith M, Harrahi I, et al. [Cystic echinococcosis in children in Tunisia: fertility and case distribution of hydatid cysts]. *Bull Soc Pathol Exot*. 2007;**100**(1):10-3.
- Col C, Col M, Lafci H. Unusual localizations of hydatid disease. *Acta Med Austriaca*. 2003;**30**(2):61-4.
- Dopchiz MC, Elisondo MC, Andresiuk MV, Maiorini E, Gutierrez AM, Muzulin PM, et al. Pediatric hydatidosis in the south-east of the Buenos Aires province, Argentina. *Rev Argent Microbiol*. 2009;**41**(2):105-11.
- Moreno J, Tellez CJ, Pardo FJ. [Hydatid disease in the Department of Health #2 of the Valencian Community (Spain)]. *Rev Esp Quimioter*. 2009;**22**(2):62-7.
- Hamamci EO, Besim H, Korkmaz A. Unusual locations of hydatid disease and surgical approach. *ANZ J Surg*. 2004;**74**(5):356-60.
- Prousalidis J, Tzardinoglou K, Sgouradis L, Katsohis C, Aletras H. Uncommon sites of hydatid disease. *World J Surg*. 1998;**22**(1):17-22.
- Tsaroucha AK, Polychronidis AC, Lyrantzopoulos N, Pitiakoudis MS, Karayiannakis AJ, Manolas KJ, et al. Hydatid disease of the abdomen and other locations. *World J Surg*. 2005;**29**(9):1161-5.
- Zahawi HM, Hameed OK, Abalkhail AA. The possible role of the age of the human host in determining the localization of hydatid cysts. *Ann Trop Med Parasitol*. 1999;**93**(6):621-7.
- Ernest E, Nonga HE, Kynsieri N, Cleaveland S. A retrospective survey of human hydatidosis based on hospital records during the period 1990-2003 in Ngorongoro, Tanzania. *Zoonoses Public Health*. 2010;**57**(7-8):e124-9.
- Sarkari B, Sadjjadi SM, Beheshtian MM, Aghaee M, Sedaghat F. Human cystic echinococcosis in Yasuj District in Southwest of Iran:

- an epidemiological study of seroprevalence and surgical cases over a ten-year period. *Zoonoses Public Health*. 2010;**57**(2):146–50.
33. Rostami Nejad N, Hoseinkhan N, Nazemalhosseini E, Cheraghipour K, Abdinia E, Zali MR. An analysis of hydatid cyst surgeries in patients referred to hospitals in Khorram-Abad, Lorestan during 2002–06. *Iranian J Parasitol*. 2007;**2**:29–33.
34. Talaiezhadeh AH, Maraghi S. Hydatid disease in children: A different pattern than adults. *Pakistan J Med Sci*. 2006;**22**(3):329–32.
35. Al-Shibani LA, Al-Eryani SM, Azazy AA, Al-Mekhlafi AM. Cases of hydatidosis in patients referred to Governmental hospitals for cyst removal in Sana'a City, Republic of Yemen. *Trop Biomed*. 2012;**29**(1):18–23.
36. Safioleas M, Misiakos EP, Dosios T, Manti C, Lambrou P, Skalkeas G. Surgical treatment for lung hydatid disease. *World J Surg*. 1999;**23**(11):1181–5.
37. Ahmadi NA, Hamidi M. A retrospective analysis of human cystic echinococcosis in Hamedan province, an endemic region of Iran. *Ann Trop Med Parasitol*. 2008;**102**(7):603–9.
38. Gonlugur U, Ozcelik S, Gonlugur TE, Arici S, Celiksoz A, Elagoz S, et al. The retrospective annual surgical incidence of cystic echinococcosis in Sivas, Turkey. *Zoonoses Public Health*. 2009;**56**(5):209–14.
39. Moro P, Schantz PM. Echinococcosis: a review. *Int J Infect Dis*. 2009;**13**(2):125–33.