

Cite this article as: Hosseini S, Samiei N, Mestres CA. The mitral annular stone: a surgical challenge. Eur J Cardiothorac Surg 2015;48:805.

## The mitral annular stone: a surgical challenge

Saeid Hosseini<sup>a,\*</sup>, Niloufar Samiei<sup>a</sup> and Carlos A. Mestres<sup>b</sup>

<sup>a</sup> Heart Valve Disease Research Center, Rajaie Cardiovascular, Medical and Research Center, Iran University of Medical Sciences, Tehran, Iran

<sup>b</sup> Cardiovascular Surgery, Hospital Clinico, University of Barcelona, Barcelona, Spain

\* Corresponding author. Department of Cardiac Surgery, Rajaie Cardiovascular, Medical and Research Center, Vali-Asr Avenue, next to Mellat Park, Tehran 1996911156, Iran. Tel: +98-912-2014181; fax: +98-21-22042026; e-mail: saeid.hosseini@yahoo.com (S. Hosseini).

Received 11 November 2014; received in revised form 10 January 2015; accepted 14 January 2015

**Keywords:** Mitral stenosis • Annular calcification • Annuloplasty

Posterior annular calcification was excised in this 29-year old Marfan patient with severe mitral regurgitation (Fig. 1). There were pliable leaflets and posterior bony calcification. Decalcification, leaflet resection, P1–P3 sliding plasty and semirigid ring annulo-

plasty were technically successful (Fig. 2A). Heavy calcification extended over the entire annulus (Fig. 2B). Complete annular decalcification is still a surgical challenge.



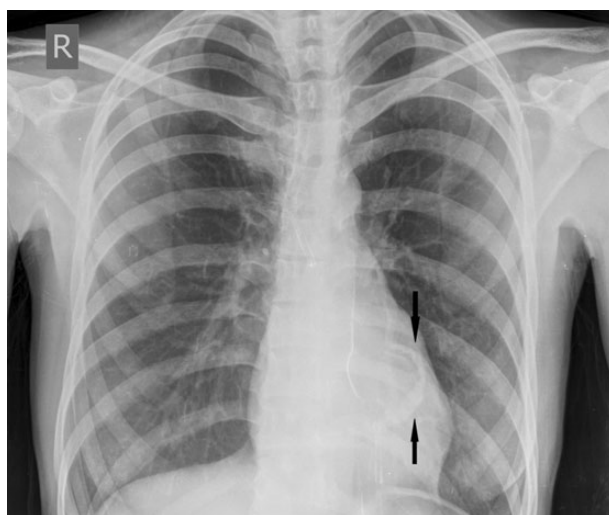

Figure 1: Preoperative chest X-ray showing a radiolucent shadow suggesting mitral annular calcification (arrows).

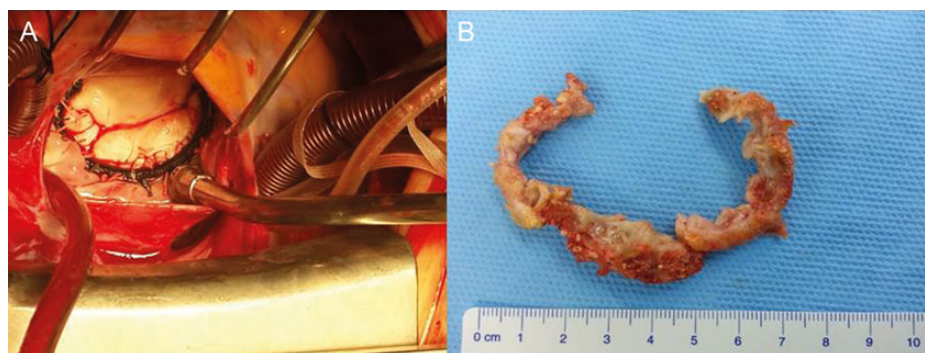

Figure 2: (A) Mitral annuloplasty with a prosthetic ring. The completed operation. (B) Gross appearance of the excised posterior annular calcification.